



Case report

Aortic annular enlargement using the Yang technique: the first reported case in the Peruvian Ministry of Health

Marycielo A. Valdez^{1,a}, Edmy Callalli Matos^{1,a}, Silvana Gonzales^{1,a,b}Received: July 14, 2026
Accepted: August 18, 2026
Online: August 20, 2026

Authors' affiliation

¹ Cardiovascular Surgery
Department, Hospital Nacional
Hipólito Unzué, MINSA, Lima,
Peru.^a Cardiothoracic surgeon.^b Head of the Department of
Cardiovascular Surgery.

Correspondence

Marycielo Alesandra Valdez Arellano
Conde de la Vega del Ren 156, Surco,
Lima, Perú.

Email

marycielo.94@gmail.com

Funding

Self-funded.

Conflicts of interest

None.

Cite as

Valdez MA, Callalli Matos E, Gonzales S. Aortic annular enlargement using the Yang technique: the first reported case in the Peruvian Ministry of Health. Arch Peru Cardiol Cir Cardiovasc. 2026;7(3). doi: 10.47487/apcyccv.v7i3.661.

ABSTRACT

Prosthesis-patient mismatch (PPM) remains an important limitation in patients with a small aortic annulus undergoing surgical aortic valve replacement. The Yang technique (Y-incision) has recently emerged as an effective alternative for achieving greater aortic annular enlargement while maintaining favorable perioperative outcomes. We report the first case of aortic annular enlargement using the Yang technique performed at our institution in a 56-year-old woman with symptomatic severe aortic stenosis and a small aortic annulus. Intraoperative evaluation revealed a 19-mm aortic annulus. After enlargement via a Y-incision and reconstruction with a bovine pericardial patch, a 23-mm mechanical prosthesis was successfully implanted without perioperative complications. Postoperative echocardiography demonstrated adequate prosthetic function, with a significant reduction in transvalvular gradients. Our initial experience suggests that the Yang technique is a safe, reproducible, and feasible option for centers introducing this procedure into their surgical practice. Although limited to a single case, the favorable outcome has encouraged our team to continue performing this technique in carefully selected patients.

Keywords: Aortic Valve; Aortic Root; Cardiac Surgery (Source: MeSH-NLM).

RESUMEN

Ampliación del anillo aórtico mediante la técnica de Yang: primer caso descrito en el Ministerio de Salud de Perú

La incompatibilidad entre la prótesis y el paciente (PPM) sigue siendo una limitación importante en pacientes con un anillo aórtico pequeño sometidos a sustitución quirúrgica de la válvula aórtica. La técnica de Yang (incisión en Y) se ha impuesto recientemente como una alternativa eficaz para lograr una mayor ampliación del anillo aórtico, al tiempo que se mantienen unos resultados perioperatorios favorables. Presentamos el primer caso de ampliación del anillo aórtico mediante la técnica de Yang realizada en nuestro centro en una mujer de 56 años con estenosis aórtica grave sintomática y un anillo aórtico pequeño. La evaluación intraoperatoria reveló un anillo aórtico de 19mm. Tras el ensanchamiento mediante una incisión en Y y la reconstrucción con un parche de pericardio bovino, se implantó con éxito una prótesis mecánica de 23 mm sin complicaciones perioperatorias. La ecocardiografía posoperatoria demostró un funcionamiento adecuado de la prótesis, con una reducción significativa de los gradientes transvalvulares. Nuestra experiencia inicial sugiere que la técnica de Yang es una opción segura, reproducible y viable para los centros que incorporen este procedimiento a su práctica quirúrgica. Aunque se limita a un único caso, el resultado favorable ha animado a nuestro equipo a seguir aplicando esta técnica en pacientes cuidadosamente seleccionados.

Palabras clave: Válvula Aórtica; Raíz Aórtica; Cirugía Cardíaca (Fuente: DeCS-BIREME). This work is licensed under a
Creative Commons Attribution
4.0 International License 4.0
Internacional

Introduction

Aortic valve replacement is one of the most frequently performed cardiac surgeries; according to Peruvian statistics, it accounts for 23.6% of cases involving isolated aortic valve replacement ⁽¹⁾. The choice of prosthesis size is based on annulus size; therefore, a safe and reproducible annular enlargement technique is the ideal treatment to prevent prosthesis-patient mismatch, which is associated with a worse clinical prognosis and lower survival ⁽²⁾.

The classic enlargement techniques (Nicks, Manouguian) remain the most widely used, having been performed since 1970 ⁽³⁾. Since 2020, the Yang technique has begun to be performed. It has demonstrated similar short-term mortality and morbidity compared with previous techniques but has also shown a greater increase in the effective orifice area of the prosthesis, as the Yang technique allows the implantation of larger prostheses. The Yang technique is based on a Y-shaped incision in the aortomitral curtain and the placement of a rectangular patch at the same site to achieve enlargement of the aortic annulus and root, with an incision extending through the adjacent coronary sinuses and the fibrous structures of the left ventricular outflow tract.

Case report

We present the case of a 56-year-old female patient with a history of controlled arterial hypertension, atrial fibrillation, and treated hypothyroidism, who, for the previous 4 years, had experienced palpitations, with precordial pain and grade II dyspnea developing approximately 1 year earlier. Body mass index was 26.2 kg/m² (weight 56 kg, height 1.46 m), and left ventricular ejection fraction (LVEF) was 70%, with severe aortic stenosis on transthoracic echocardiography: peak velocity 4.4 m/s, mean gradient 45.6 mmHg, and effective valve area 0.77 cm²; the aortic annulus measured 21 mm on transesophageal

echocardiography. Angio-CT measured the AV annulus at 21 mm (**Fig. 1A-C**). The patient was admitted to the operating room hemodynamically stable.

Intraoperative findings revealed an aortic annulus of 19 mm, which did not permit the placement of at least a No. 21 valve, the size indicated by the patient's BMI. Because conventional techniques can enlarge the aortic annulus by at most 1 to 2 sizes, adequate valve placement for this patient could not be guaranteed; the surgical team, therefore, decided to perform the first Yang technique enlargement at our institution.

Surgical technique

A median sternotomy was performed, and cardiopulmonary bypass was established using standard aortic and bicaval cannulation. Following aortic cross-clamping, Custodiol® (HTK) solution was administered for myocardial protection. An oblique aortotomy was performed, and the incision was extended in a Y-shaped fashion into the left and non-coronary sinuses. The fibrous portion of the aortic annulus was partially divided to allow for annular enlargement. A bovine pericardial patch was used because Dacron patches are not routinely available in our institution. The patch was then sutured to reconstruct and enlarge the aortic root according to the Yang technique. Valve sizing was subsequently performed using No. 21 and No. 23 sizers, with the No. 23 sizer providing the best fit after annular enlargement. A 23-mm Medtronic Open Pivot™ bileaflet mechanical prosthesis was then implanted using the standard technique. The pericardial patch was subsequently trimmed into a triangular configuration to achieve an appropriate anatomical fit and was incorporated into the closure of the aortotomy. The prosthetic valve demonstrated satisfactory seating and leaflet mobility on direct inspection, and the patient was successfully weaned from cardiopulmonary bypass without difficulty. Our patient had a cardiopulmonary bypass (CPB) time of 3 hours and

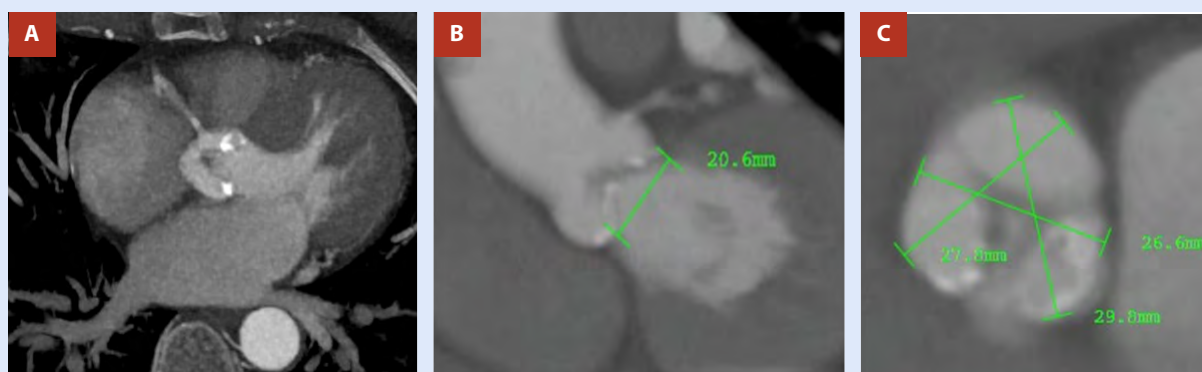

Figure 1. A. Preoperative CT imaging revealing severe aortic annular calcification. B. Aortic annular dimensions measured by CT. C. Intersinus dimensions assessed by CT.

5 minutes and an aortic cross-clamp time of 2 hours and 47 minutes (**Fig. 2A–C**).

Follow-up

In the first enlargement performed with the Yang technique at our center, a 3-size enlargement of the aortic annulus was achieved without perioperative complications and with good short-term outcomes. The ICU stay was 5 days, prolonged by delayed extubation due to congestion and signs of hospital-acquired pneumonia, which were subsequently ruled out; total hospitalization was 7 days. The postoperative echocardiogram reported a normally seated, normally functioning mechanical aortic prosthesis, demonstrating a significant reduction in mean transvalvular aortic gradient to 20 mmHg, a peak velocity of 3.5 m/s, and an effective aortic area of 1.25 cm², with LVEF at 58%. The patient currently has 45 days of postoperative follow-up, with no adverse events, and continues outpatient monitoring.

Discussion

The Yang technique is a novel, reproducible procedure across different centers, including our own; it carries a low rate of mortality and morbidity compared with previous techniques and demonstrates a considerable capacity to achieve substantial annular enlargement—particularly relevant in our country, where many patients present with small aortic annuli requiring enlargement for a better hemodynamic outcome of the prosthesis.^(4–9)

In fact, Yang aortic root enlargement was described using a Dacron patch; we used a bovine pericardial patch

because Dacron patches are not routinely available at our institution. Li *et al.* reported five successful cases, and another case performed in Peru using a pericardial patch has also been reported. These reports have demonstrated satisfactory results with bovine pericardium, supporting its use as a viable alternative, particularly in resource-limited settings.^(4,10)

Recent evidence supports the safety and efficacy of this technique, along with hemodynamic improvement on echocardiographic follow-up after the implantation of larger prostheses. However, it remains unclear whether this hemodynamic improvement translates into lower mortality or better long-term patient outcomes.^(6–9)

It should also be noted that the use of larger bioprosthetic valves, made possible through annular enlargement via the Yang technique, may offer an advantage should a future valve-in-valve TAVR (transcatheter aortic valve replacement) procedure be required, as the pre-existing prosthetic valve would be more likely to retain a favorable effective orifice area.⁽⁷⁾

Long-term studies are still needed to assess the impact on quality of life, changes in cardiac structure, and additional clinical outcomes.

Ethical Aspects

Informed consent for publication of the case was obtained in accordance with institutional regulations.

Authors' contributions

EC, MV: conceptualization, methodology, data curation, writing- original draft preparation. **SG:** supervision, validation, project administration, writing – review & editing.

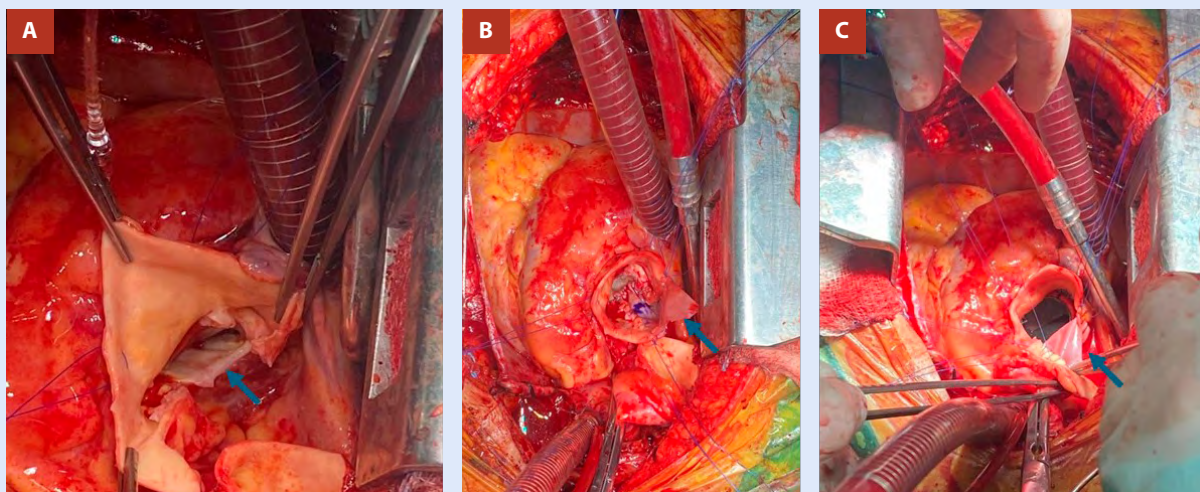

Figure 2. **A.** Extended aortotomy through the commissure between the left coronary and noncoronary sinuses, extending below the aortic annulus to create the characteristic Y-shaped incision (arrow). **B.** Reconstruction using a bovine pericardial patch, with suturing performed from the distal edges toward the proximal aspect of the Y incision (arrow). **C.** Implanted mechanical prosthesis (arrow).

References

1. Silva-Tejada H, Sisniegas-Razón J, Martínez-Ninanqui F, Díaz-Chávez Z, Ríos-Ortega JC. Perioperative morbidity and mortality of cardiac surgeries at the Instituto Nacional Cardiovascular, Lima, Peru, during the year 2023. *Arch Peru Cardiol Cir Cardiovasc.* 2025;6(1):36-43. doi: 10.47487/apcyccv.v6i1.446.
2. Sá MP, Jacquemyn X, Van den Eynde J, Chu D, Serna-Gallegos D, Ebels T, *et al.* Impact of prosthesis-patient mismatch after surgical aortic valve replacement: Systematic review and meta-analysis of reconstructed time-to-event data of 122,989 patients with 592,952 patient-years. *J Am Heart Assoc.* 2024;13(7):e033176. doi: 10.1161/JAHA.123.033176.
3. Grubb KJ. Aortic root enlargement during aortic valve replacement: Nicks and Manouguian techniques. *Oper Tech Thorac Cardiovasc Surg.* 2015;20(3):206-18. doi: 10.1053/j.optechstcvs.2016.02.004.
4. Paredes-Acevedo FE, Martínez-Ninanqui FW, Morón-Castro J, Ríos-Ortega JC. Yang aortic root enlargement through ministernotomy in an obese patient. *Cir Cardiovasc.* 2024;31(3):137-9. doi: 10.1016/j.circv.2024.02.004.
5. Yang B. A novel simple technique to enlarge the aortic annulus by two valve sizes. *JTCVS Tech.* 2021;5:13-16. doi: 10.1016/j.xjtc.2020.10.038.
6. Yang B, Ghita C, Palmer S. Y-incision aortic root enlargement with modified aortotomy. *Ann Thorac Surg.* 2022;114(6):e479-e481. doi: 10.1016/j.athoracsur.2022.03.013.
7. Chen SA, Do-Nguyen CC, Titsworth M, Yang B. Aortic Annular Enlargement: Y-Incision Rationale, Technique, and Outcomes. *Ann Thorac Surg.* 2025;119(6):1151-1165. doi: 10.1016/j.athoracsur.2025.01.016.
8. Wang GX, Zhang S, Xu F. The Y-incision with a new roof technique to enlarge the aortic root. *JTCVS Tech.* 2025;31:34-38. doi: 10.1016/j.xjtc.2025.02.013.
9. Akansel S, Rogers LJ, Hinkov H, Kofler M, Kempfert J. Endoscopic Aortic Valve Replacement With Bo Yang Annular Enlargement Technique. *Innovations (Phila).* 2025;20(2):129-130. doi: 10.1177/15569845251320620.
10. Li J, Yang T, Wu N, Qin Y, Gao J, Liu Z, Yang L, Wang X. Aortic annulus reconstruction with bovine pericardium during aortic valve replacement for severe calcific aortic stenosis. *J Cardiothorac Surg.* 2025;20(1):272. doi: 10.1186/s13019-025-03505-8.