



Case report

Case report of heterotaxy syndrome with sinus node dysfunction and left ventricular hypertrabeculation: clinical and genetic insights

María Gabriela Matta^{1,a}, Prithviraj Dhone^{1,b}, Edward Dababneh^{1,c}, Vaseekaran Gopalapillai^{1,c}, Clayton Sciberras^{1,d}, Kevin Ng^{1,e}, Nasser Mohamed Essack^{1,f}Received: May 21, 2025
Accepted: July 15, 2025
Online: July 25, 2025

Author's affiliation

¹ Department of Cardiology, Division of Specialist Medical Services, Gold Coast Hospital and Health Services, Southport, QLD 4215, Australia.^a Cardiologist specialized in cardiac imaging.^b General physician.^c Cardiology fellow.^d BiomedSc.^e Cardiac electrophysiologist.^f Cardiologist.

Correspondence

María Gabriela Matta
Hospital Blvd, Southport QLD 4215, Australia.

Email

Gaby.Matta@health.qld.gov.au

Funding

Self-funded

Conflict of interest

The authors declare no conflicts of interest

Cite as

Matta MG, Dhone P, Dababneh E, Gopalapillai V, Sciberras C, Ng K, et al. Case report of heterotaxy syndrome with sinus node dysfunction and left ventricular hypertrabeculation: clinical and genetic insights. 2025;6(3):186-191. Arch Peru Cardiol Cir Cardiovasc. doi: 10.47487/apcyccv.v6i3.496.



This work is licensed under a Creative Commons Attribution 4.0 International License.

ABSTRACT

We present the case of a 41-year-old woman with left atrial isomerism, severe sinus node dysfunction, and left ventricular hypertrabeculation, who required implantation of a dual-chamber implantable cardioverter-defibrillator with left bundle branch area pacing. Her family history revealed multiple cases of heterotaxy and conduction disorders. Genetic testing identified a heterozygous interstitial duplication on chromosome 17q23.2 involving the MED13 gene, whose clinical significance has not yet been determined.

Keywords: Heterotaxy Syndrome; Sick Sinus Syndrome; Ventricular Dysfunction; Genetic Diseases (Source: MeSH-NLM).

RESUMEN

Reporte de caso de síndrome de heterotaxia con disfunción del nodo sinusal e hipertrabeculación del ventrículo izquierdo: perspectivas clínicas y genéticas

Presentamos el caso de una mujer de 41 años con isomerismo auricular izquierdo, disfunción severa del nodo sinusal e hipertrabeculación del ventrículo izquierdo, quien requirió la implantación de un desfibrilador automático implantable bicameral con estimulación en la región de la rama izquierda del haz de His. Su historia familiar reveló múltiples casos de heterotaxia y trastornos de la conducción. El estudio genético identificó una duplicación intersticial heterocigota en el cromosoma 17q23.2 que incluye el gen *MED13*, cuya implicancia clínica aún no ha sido determinada.

Palabras clave: Síndrome de Heterotaxia; Síndrome del Seno Enfermo; Disfunción Ventricular; Enfermedades Genéticas (Fuente: DeCS-BIREME).

Introduction

Heterotaxy syndrome, or situs ambiguus, is a rare congenital disorder affecting the lateralization of thoracoabdominal organs, with an estimated prevalence of 1 in 10,000 live births. It is characterized by a spectrum of cardiac and extracardiac anomalies, including intestinal malrotation, polysplenia or asplenia, and venous anomalies, which reflect the complex interplay of genetic and embryological factors during organ development. Cardiac manifestations commonly include septal defects, atrioventricular canal defects, and atrial isomerism, with inheritance patterns that range from sporadic to various forms of genetic transmission.⁽¹⁻³⁾

Beyond structural anomalies, heterotaxy is associated with sinoatrial dysfunction and left ventricular hypertrabeculation (LVHT, previously referred to as left ventricular non-compaction), a myocardial disorder that predisposes individuals to arrhythmias, systolic dysfunction, and thromboembolism. Although mutations in several genes have been implicated in both heterotaxy and LVHT, the genetic basis underlying their co-occurrence remains incompletely understood⁽⁴⁻⁸⁾. This report presents a case of heterotaxy syndrome with sinus nodal dysfunction and LVHT, adhering to the CARE guidelines for case reporting.

Case report

A 41-year-old physically active woman who regularly attended the gym and had no major cardiovascular risk factors presented to the emergency department with lightheadedness, palpitations, and shortness of breath. Her medical history included a diagnosis of left atrial isomerism, confirmed by cardiac magnetic resonance imaging (MRI) and thoracoabdominal computed tomography (CT), which demonstrated polysplenia, intestinal malrotation, and azygos continuation of the inferior vena cava (IVC). She also had longstanding sinoatrial disease with bradycardia, which had been asymptomatic and managed conservatively. Her family history was notable for a mother diagnosed with atrial fibrillation at 40 years old and pulmonary stenosis. She also had two daughters, aged 8 and 10, both with malrotation syndrome, polysplenia, and interrupted IVC. One of her daughters required a pacemaker at age 10 due to conduction abnormalities.

Approximately six years prior to presentation, the patient underwent a comprehensive evaluation for persistent bradycardia and a family history of arrhythmias. An exercise stress test performed at that time demonstrated a workload of 12 METs, with a maximum heart rate of 145 bpm (70% of the predicted value). The exercise electrocardiogram (ECG) revealed a junctional rhythm with high-grade atrioventricular (AV) dissociation, along with frequent premature ventricular contractions (PVCs) and ventricular couplets during exertion.

Genetic testing ruled out pathogenic mutations in genes associated with sodium channelopathies and other inherited arrhythmia syndromes. Additional investigations, including

a cardiac gene panel and laterality gene analysis, were negative for clinically significant variants. A single nucleotide polymorphism (SNP) array identified a variant of unknown clinical significance (VUS). Transthoracic echocardiography at that time demonstrated a left ventricle of normal size and function, with apical trabeculations and no evidence of valvular disease. Cardiac MRI also showed left ventricular hypertrabeculation; however, the findings did not fulfill diagnostic criteria for LVHT. Further genomic analysis using the Illumina Infinium CytoSNP 850K Array revealed a heterozygous interstitial duplication at chromosome 17q23.2 involving a portion of the MED13 gene.

At the time of the current presentation, the ECG revealed junctional bradycardia with functional AV dissociation consistent with isorhythmic AV dissociation, indicative of severe sinus node dysfunction. Other findings included bifocal PVCs, a QRS duration of 60 msec, and right-axis deviation without evidence of right bundle branch block (RBBB) (**Figure 1A**). A Holter monitor conducted earlier in the year showed similar findings, including isorhythmic AV dissociation (**Figure 1B**). Continuous telemetry during her hospital stays confirmed persistent isorhythmic AV dissociation, severe junctional bradycardia, bifocal PVCs, and short runs of ventricular bigeminy, without episodes of non-sustained ventricular tachycardia or pauses exceeding 2.5 seconds. Laboratory findings were unremarkable.

A contrast-enhanced echocardiogram demonstrated a moderately dilated left ventricle with prominent trabeculations, now meeting criteria for LVHT. The ratio of noncompacted to compacted myocardium exceeded 2.3 at end-systole, primarily involving the inferolateral walls and apex per Jenni criteria, with additional right ventricular involvement. Left ventricular ejection fraction (EF) was mildly reduced (~45%), and the right ventricle was dilated but maintained normal systolic function (**Figure 2**).

Cardiac MRI confirmed the diagnosis of LVHT, revealing hypertrabeculation in the anterolateral, inferolateral, and inferior walls, with a noncompacted-to-compacted ratio $\geq 6:1$ at end-diastole in multiple segments. More than 25% of the left ventricular myocardial mass was classified as noncompacted. No gadolinium enhancement was observed, ruling out myocardial fibrosis (**Figures 3A, 3B, and 4A**). Native T1 mapping values were within normal limits (**Figure 4B**). Left ventricular function was mildly reduced, with an EF of 45%. No valvular abnormalities were identified.

After a shared decision-making process and following a multidisciplinary Heart Team discussion, the patient underwent successful implantation of a dual-chamber implantable cardioverter-defibrillator (ICD) configured for left bundle branch area pacing. This decision was based on two key considerations: first, the presence of chronotropic incompetence demonstrated on stress echocardiography, which confirmed the need for reliable pacing support; and second, concern for increased arrhythmic risk given her underlying structural heart disease and electrocardiographic abnormalities, prompting prophylactic ICD implantation.

Despite the technical challenge of a thin interventricular septum (6 mm), deep septal left ventricular pacing was successfully achieved, minimizing the risk of pacing-induced cardiomyopathy

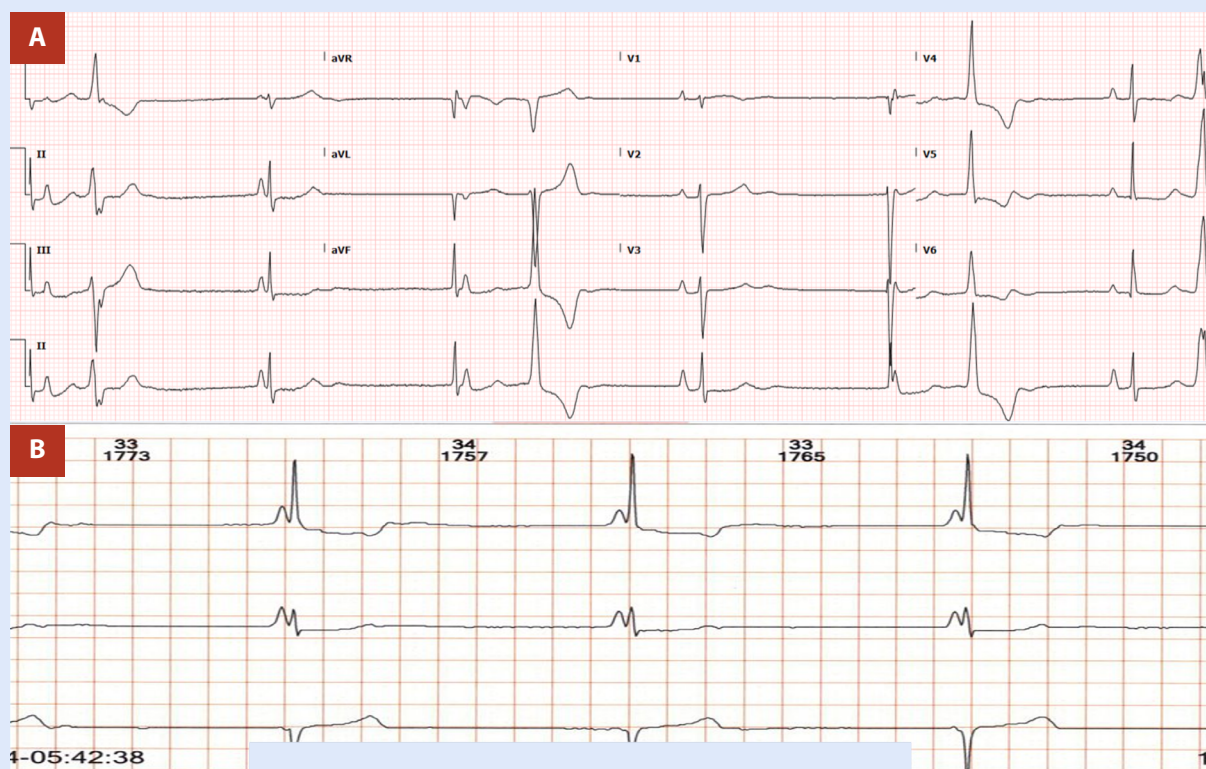

Figure 1. A. ECG showing isorhythmic AV dissociation and bifocal PVCs. B. Holter monitoring showing isorhythmic AV dissociation, with both sinus node and junctional escapes at similar rates.

associated with right ventricular pacing. Defibrillator and right atrial leads were also appropriately positioned. Device testing confirmed 1:1 AV conduction up to 130 beats per minute. Post-procedural ECG demonstrated satisfactory atrial pacing (**Figure 1S- supplementary material**).

The patient was discharged in stable condition and scheduled for follow-up in the electrophysiology clinic.

Discussion

Left atrial isomerism, as seen in this patient, is distinct from its right-sided counterpart, which is frequently associated with asplenia and a higher risk of complete atrioventricular block. In contrast, left atrial isomerism is more commonly linked to

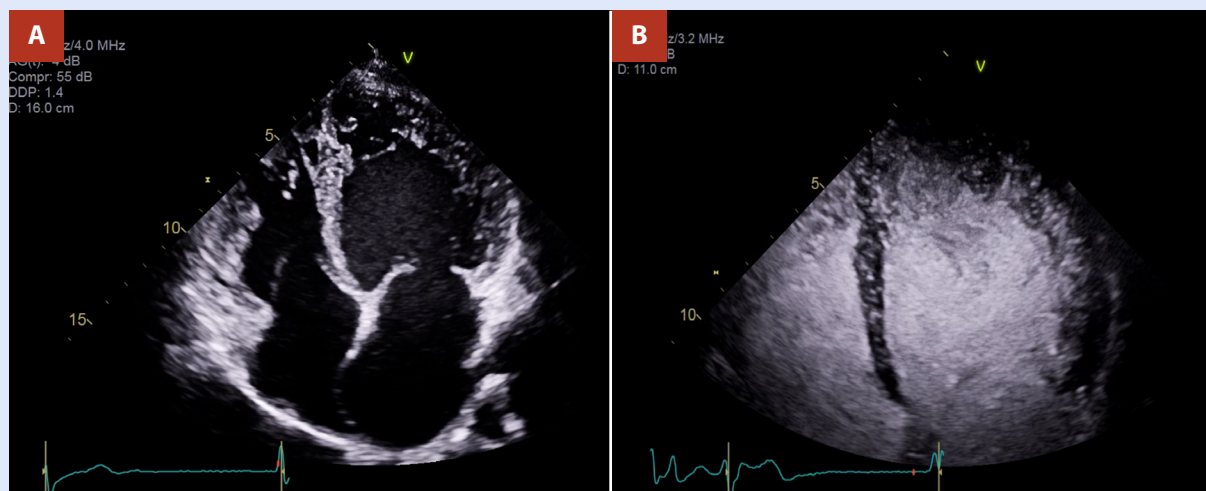

Figure 2. Echocardiogram in apical four-chamber view without (A) and with contrast (B) showing left ventricular hypertrabeculation, dilatation, and mildly impaired left ventricular systolic function.

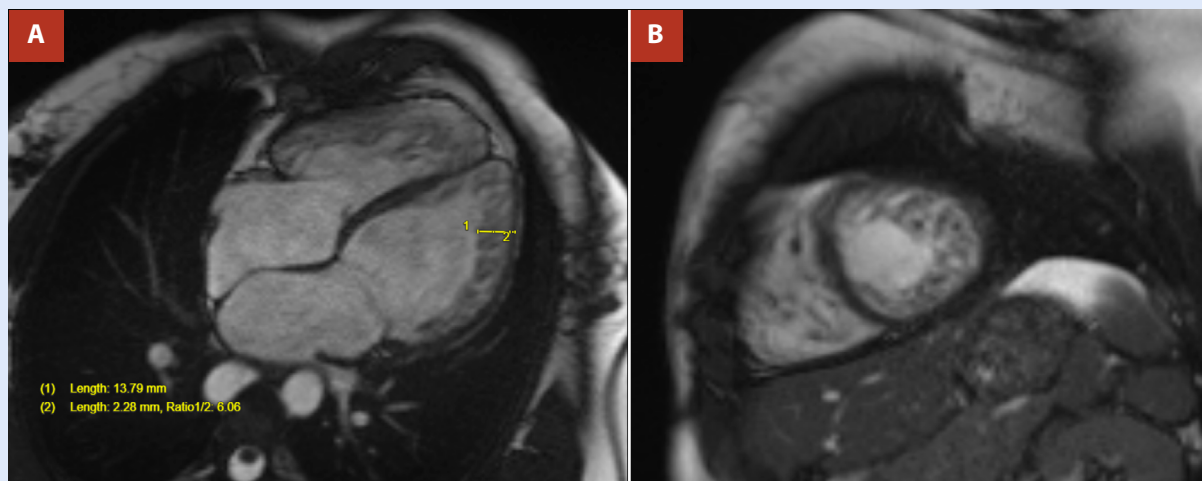

Figure 3. Cardiac MRI. Cine images in four chambers (A) and short-axis mid-ventricular (B) showing hypertrabeculation in the right and left ventricles.

sinoatrial dysfunction and polysplenia. The abnormal atrial arrangement disrupts normal sinus node function. While both subtypes can feature twin atrioventricular nodes and shifting P waves, the absence of significant atrioventricular conduction disease in left atrial isomerism differentiates it from right atrial isomerism.⁽¹⁻⁵⁾

Heterotaxy and LVHT have also been linked. A retrospective review reported the presence of LVHT in 7.5% of patients with heterotaxy.⁽⁶⁾ Although several genes associated with heterotaxy

have been identified—such as *MMP21*, *C1orf127*, *CCDC39*, *CIROP*, *DNAF3*, *DNAH5*, *DNAH9*, *MNS1*, *ZIC3*, *CFC1*, and *GDF1*—the genetic basis of heterotaxy remains elusive in most cases.⁽⁷⁻¹⁰⁾ A potential linkage on chromosome 6p has been suggested, but a specific gene directly explaining the co-occurrence of LVHT and heterotaxy has not been identified.⁽¹¹⁾ Similarly, while sinus node dysfunction can be associated with mutations in genes involved in cardiac conduction (e.g., *HCN4*), its relationship with LVHT remains unclear.^(5,12-14) A summary of known genetic mutations

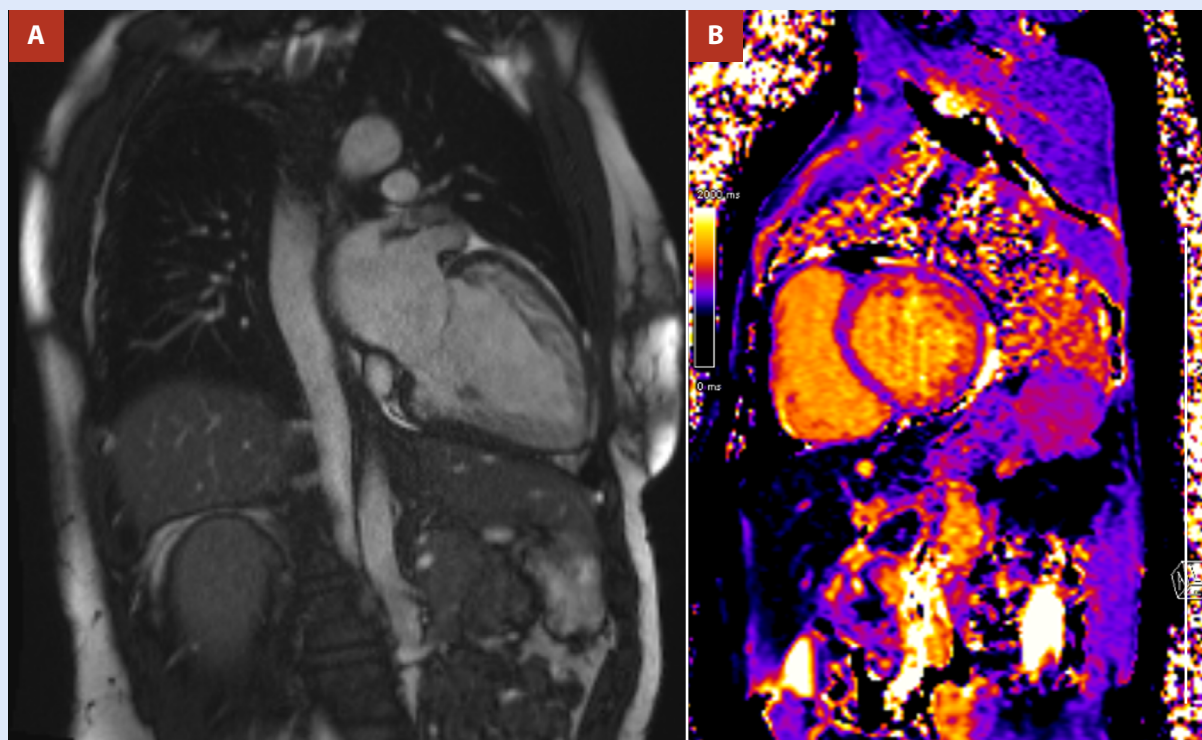

Figure 4. Cardiac MRI. Cine images in two chambers showing hypertrabeculation (A) and native T1 mapping (B) showing normal values.

associated with LVHT and sinus node dysfunction is provided in **Supplementary Tables 1S and 2S**, respectively. Notably, the genes implicated in these three conditions—heterotaxy, LVHT, and sinus node dysfunction—are distinct, further underscoring the complexity of their genetic interplay.

In our patient, genetic testing for sodium channelopathies and laterality, including *SCN5A* mutations, was negative. Genetic testing for the patient's two daughters was also negative for channelopathies. Microarray analysis was not conducted on the mother, and both daughters have normal genetic test results. The only genomic variation identified in the patient was a heterozygous interstitial duplication at chromosome 17q23.2. This duplication encompasses part of the *MED13* gene, a component of the Mediator complex, which plays a crucial role in regulating gene transcription during development. **Figure 5** shows the family pedigree.

Although *MED13* has not been directly linked to heterotaxy, sinus node dysfunction, or LVHT in current literature or genetic databases^(15,16), its involvement in developmental pathways suggests a possible, albeit unproven, contribution to the patient's phenotype. Notably, a de novo missense variant in *MED13* was recently reported in an infant with congenital heart anomalies and multiple developmental abnormalities, raising the possibility of a broader role for this gene in cardiac morphogenesis.⁽¹⁵⁾

Management of sinus node dysfunction in the setting of heterotaxy and LVHT must be personalized, balancing the severity of conduction abnormalities and arrhythmia risk.⁽¹⁷⁾ Although current ESC guidelines do not provide specific recommendations for ICD implantation in patients with LVHT and a left ventricular ejection fraction greater than 35%, the evidence regarding ICD use in LVHT patients remains limited.⁽¹⁷⁻¹⁹⁾ In this case, the combination of chronotropic incompetence, arrhythmic risk, and the patient's



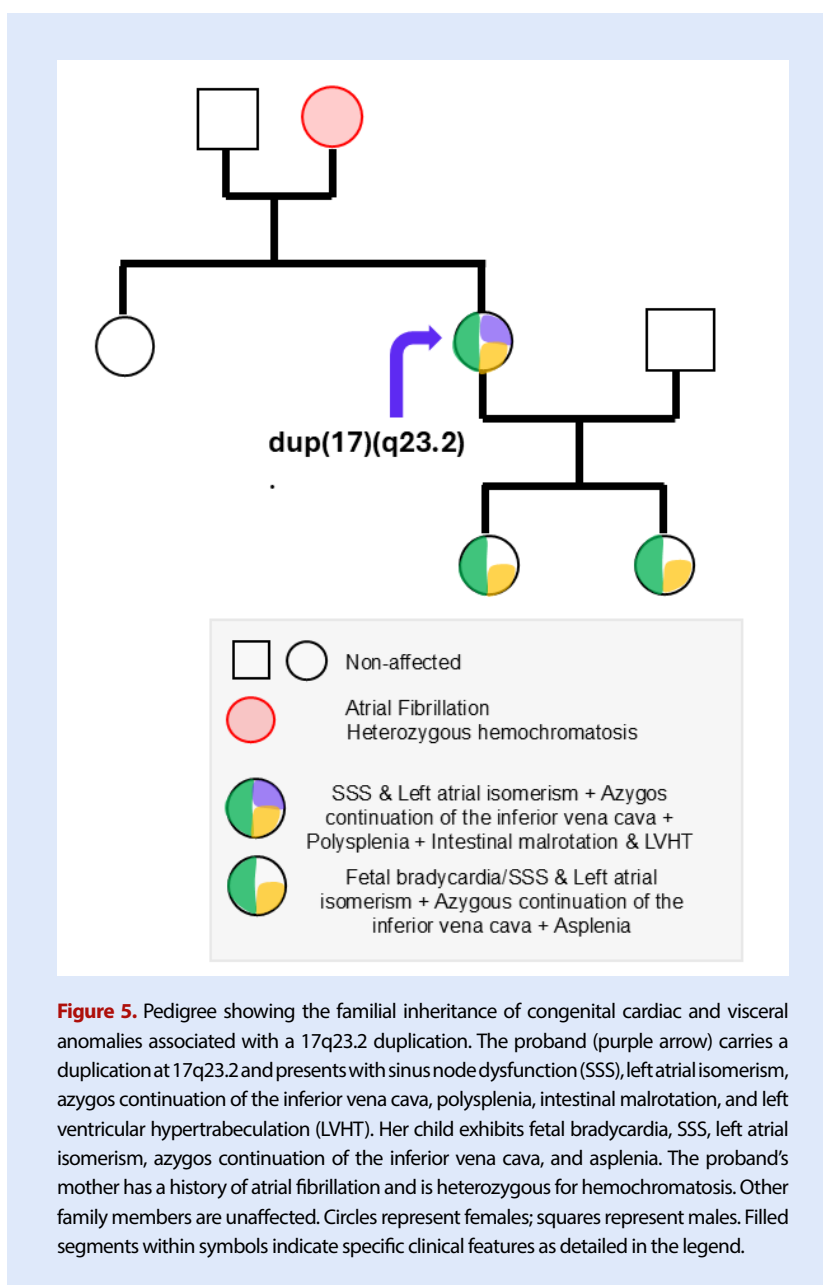

genetic profile, the decision was made to proceed with the ICD implantation as a preventive measure against sudden cardiac arrest.

Left bundle branch pacing was selected to reduce the risk of pacing-induced cardiomyopathy, a known complication of traditional right ventricular pacing, particularly in patients with left ventricular dysfunction.⁽²⁰⁾ This approach aims to provide effective bradycardia support while mitigating potential long-term adverse effects on ventricular function, thereby improving the patient's overall prognosis.

In conclusion, this case exemplifies the complexity of managing patients with heterotaxy syndrome, particularly when coexisting with sinus node dysfunction and LVHT. It underscores the importance of individualized care that incorporates detailed anatomical, electrophysiological, and genetic evaluation. Notably, this is the first report—based on current literature—to identify a duplication involving the *MED13* gene in a patient presenting with this triad of conditions. While the pathogenicity of this variant remains uncertain, its involvement in developmental transcriptional

regulation raises the possibility of a novel genetic contribution to the heterotaxy–LVHT–sinus node dysfunction spectrum. This finding highlights the need for further investigation into the role of *MED13* in cardiac laterality, morphogenesis, and conduction system development.

Ethical aspects

This case report was conducted in accordance with the ethical guidelines of Gold Coast University Hospital, with patient data anonymized to ensure confidentiality. Written informed consent was obtained from the patient for publication of this case report and any accompanying images.

Author contribution

MGM: Conceptualization, Writing – original draft, Writing – review & editing, **PD:** Writing – original draft, Data curation, **ED:** Writing – review & editing, **CS:** Visualization, Data curation, **VG:** Investigation, Data curation, **KN:** Conceptualization, Writing – review & editing, **NE:** Supervision, Writing – review & editing.

References

- Soofi M, Alpert MA, Barbadora J, Mukerji B, Mukerji V. Human Laterality Disorders: Pathogenesis, Clinical Manifestations, Diagnosis, and Management. *Am J Med Sci*. 2021;362(3):233–242. doi: 10.1016/j.amjms.2021.05.020.
- Tatar IG, Ergun O, Altunoglu H, Tatar T. Heterotaxia associated with polysplenia. *BMJ Case Rep*. 2014;2014:bcr2014206358. doi: 10.1136/bcr-2014-206358.
- Bellchambers HM, Ware SM. ZIC3 in Heterotaxy. *Adv Exp Med Biol*. 2018;1046:301–327. doi: 10.1007/978-981-10-7311-3_15.
- Gerecke BJ, Engberding R. Noncompaction Cardiomyopathy—History and Current Knowledge for Clinical Practice. *J Clin Med*. 2021;10(11):2457. doi: 10.3390/jcm10112457.
- Kayvanpour E, Sedaghat-Hamedani F, Gi WT, Tugrul OF, Amr A, Haas J, et al. Clinical and genetic insights into non-compaction: a meta-analysis and systematic review on 7598 individuals. *Clin Res Cardiol*. 2019;108(11):1297–1308. doi: 10.1007/s00392-019-01465-3.
- Martinez HR, Ware SM, Schamberger MS, Parent JJ. Noncompaction cardiomyopathy and heterotaxy syndrome. *Prog Pediatr Cardiol*. 2017;46:23–27. doi: 10.1016/j.ppedcard.2017.06.007.
- Kostiuk V, Kabir R, Akbari R, Rushing A, Gonz��les D, Kim A, et al. CACNA1G, A Heterotaxy Candidate Gene, Plays a Role in Ciliogenesis and Left-Right Patterning in *Xenopus tropicalis*. *Genesis*. 2025;63(1):e70009. doi: 10.1002/dvg.70009.
- Pasquetti D, Tesolin P, Perino F, Zampieri S, Bobbo M, Caiffa T, et al. Expanding the Molecular Spectrum of MMP21 Missense Variants: Clinical Insights and Literature Review. *Genes (Basel)*. 2025;16(1):62. doi: 10.3390/genes16010062.
- Al-Korashy M, Binomar H, Al-Mostafa A, Al-Mogarrri I, Al-Oufi S, Al-Admawi M, et al. Genetic Analysis of Heterotaxy in a Consanguineous Cohort. *Clin Genet*. 2025;107(2):224–230. doi: 10.1111/cge.14641.
- Liu H, Gigu��t-Valard AG, Simonet T, Szenker-Ravi E, Lambert L, Vincent-Delorme C, et al. Next-generation sequencing in a series of 80 fetuses with complex cardiac malformations and/or heterotaxy. *Hum Mutat*. 2020;41(12):2167–2178. doi: 10.1002/humu.24132.
- Wessels MW, De Graaf BM, Cohen-Overbeek TE, Spitaels S, Groot-de Laat L, Ten Cate F, et al. A new syndrome with noncompaction cardiomyopathy, bradycardia, pulmonary stenosis, atrial septal defect and heterotaxy with suggestive linkage to chromosome 6p. *Hum Genet*. 2008;122(6):595–603. doi: 10.1007/s00439-007-0436-x.
- Schweizer PA, Schr��ter J, Greiner S, Haas J, Yampolsky S, Mereles D, et al. The symptom complex of familial sinus node dysfunction and myocardial noncompaction is associated with mutations in the HCN4 channel. *J Am Coll Cardiol*. 2014;64(8):757–67. doi: 10.1016/j.jacc.2014.06.1155.
- Ishikawa T, Ohno S, Murakami T, Horigome H, Horie M, Makita N, et al. Sick sinus syndrome with HCN4 mutations shows early onset and frequent association with atrial fibrillation and left ventricular noncompaction. *Heart Rhythm*. 2017;14(5):717–724. doi: 10.1016/j.hrthm.2017.01.020. Erratum in: *Heart Rhythm*. 2020;17(9):1631. doi: 10.1016/j.hrthm.2020.07.012.
- Brunet-Garcia L, Odori A, Fell H, Field L, Roberts A, Starling S, et al. Noncompaction Cardiomyopathy, Sick Sinus Disease, and Aortic Dilatation: Too Much for a Single Diagnosis? *JACC Case Rep*. 2022;4(5):287–293. doi: 10.1016/j.jaccas.2022.01.013.
- Tolmacheva E, Bolshakova AS, Shubina J, Rogacheva M, Ekimov A, Porudovskaya J, et al. Expanding phenotype of MED13-associated syndrome presenting novel de novo missense variant in a patient with multiple congenital anomalies. *BMC Med Genomics*. 2024;17(1):130. doi: 10.1186/s12920-024-01857-z.
- Firth HV, Richards SM, Bevan AP, Clayton S, Corpas M, Rajan D, et al. DECIPHER: Database of Chromosomal Imbalance and Phenotype in Humans Using Ensembl Resources. *Am J Hum Genet*. 2009;84(4):524–33. doi: 10.1016/j.ajhg.2009.03.010.
- Tumolo A, Nguyen D. Spectrum of Cardiac Arrhythmias in Isolated Ventricular Non-Compaction. *J Innov Card Rhythm Manag*. 2017;8:2774–2783. doi: 10.19102/icrm.2017.080701.
- Paluszkiwicz J, Milting H, Ka��zna-Oleksy M, Pyda M, Janus M, Korperich H, et al. Left Ventricular Non-Compaction Cardiomyopathy—Still More Questions than Answers. *J Clin Med*. 2022;11(14):4135. doi: 10.3390/jcm11144135.
- Bilal MI, Ansari FA, Gondal MUR, Aftab M, Qureshi AM, Kassis-George H. Exploring the Unknown: Appreciating the Challenges of Non-compaction Cardiomyopathy. *Cureus*. 2024;16(5):e61142. doi: 10.7759/cureus.61142.
- Curtis AB, Worley SJ, Adamson PB, Chung ES, Niazi I, Sherfese L, et al. Biventricular pacing for atrioventricular block and systolic dysfunction. *N Engl J Med*. 2013;368(17):1585–1593. doi: 10.1056/NEJMoa1210356.